

ViewPoint 6

GE Healthcare

**Requesting Provider:**

Albert Walsh, MD
West End OB-GYN
980 Main Street
Kokomo IN 46901

WH GE-DEMO

DOB: 2/15/1988, 30 years
MRN: 458321
Exam Date: 5/1/2018
Report finalized

Pelvic Ultrasound Examination

Indication

Pelvic Pain

Assessment

LMP on 4/15/2018. Day of cycle 17. Cycle: regular cycle

Method

Transvaginal ultrasound examination. View: Good view

Uterus

Normal. Long 90 mm x ap 50 mm x tr 40 mm
Position: anteverted
Endometrial thickness, total 5.0 mm
No fibroids identified

Right Ovary

Normal. Size 35 mm x 25 mm x 15 mm
No cysts identified

Left Ovary

Normal. Size 37 mm x 22 mm x 18 mm
No cysts identified

Cul de Sac

Normal. No free fluid visualized

Impression

Transabdominal and transvaginal ultrasound reveals normal uterus, ovaries, adnexa and cul-de-sac. No cysts or masses are seen.



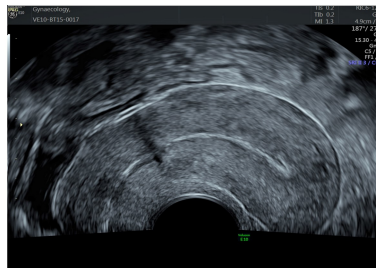

Alan Jeffries, MD
Reading physician
Electronically signed by Alan Jeffries, MD at 11:35 AM on 11/10/2020

Lisa Brown, RDMS
Sonographer